

(58) **Field of Classification Search**
CPC G06F 3/048–04897; G06F 19/321; G06F 19/324; G06F 19/34; G01N 21/00; G01N 21/3577; G01R 33/543; G06H 40/20; A61B 5/0013; A61B 5/055
See application file for complete search history.

2017/0052652	A1 *	2/2017	Denton	G06Q 50/01
2020/0273160	A1 *	8/2020	Zhang	G16H 30/40
2020/0297231	A1 *	9/2020	Yamagata	A61B 5/743
2022/0027555	A1 *	1/2022	Dvorak	G06F 3/0482
2022/0139029	A1 *	5/2022	Birenbaum	G16H 30/40 715/784

(56) **References Cited**
U.S. PATENT DOCUMENTS

10,964,130	B1 *	3/2021	Dixit	G05B 23/0283
D934,898	S *	11/2021	Phung	D14/486
D943,607	S *	2/2022	Phung	D14/485
D946,022	S *	3/2022	Nuttbrown	D14/491
D951,284	S *	5/2022	Nasu	D14/486
D967,158	S *	10/2022	Coenen	D14/486
D975,122	S *	1/2023	Freitag	D14/486
D991,281	S *	7/2023	Montgomery	D14/485
D991,284	S *	7/2023	Freitag	D14/486
D997,970	S *	9/2023	Tolentino	D14/486
2014/0098933	A1 *	4/2014	Profio	A61B 6/03 345/1.3
2016/0188815	A1 *	6/2016	Kudo	G06F 3/0481 705/2

OTHER PUBLICATIONS

A Review of Existing and Potential Computer User Interfaces for Modern Radiology, by Iannessi, insightimaging.springeropen.com [online], published on May 16, 2018, [retrieved on Feb. 16, 2023], retrieved from the Internet <URL: <https://insightsimaging.springeropen.com/articles/10.1007/s13244-018-0620-7>> (Year: 2018).*

Annalise CXR Kick-off Video, by I-MED Radiology Network, YouTube [online], published on Aug. 5, 2021, [retrieved on Feb. 16, 2023], retrieved from the Internet <URL: <https://www.youtube.com/watch?v=RDWxfhjGWk4>> (Year: 2021).*

Pacs Web Interface 2, by Büyüktombak, dribbble.com [online], published on Aug. 9, 2019, [retrieved on Feb. 16, 2023], retrieved from the Internet <URL: <https://dribbble.com/shots/6958501-Pacs-Web-Interface-2>> (Year: 2019).*

* cited by examiner

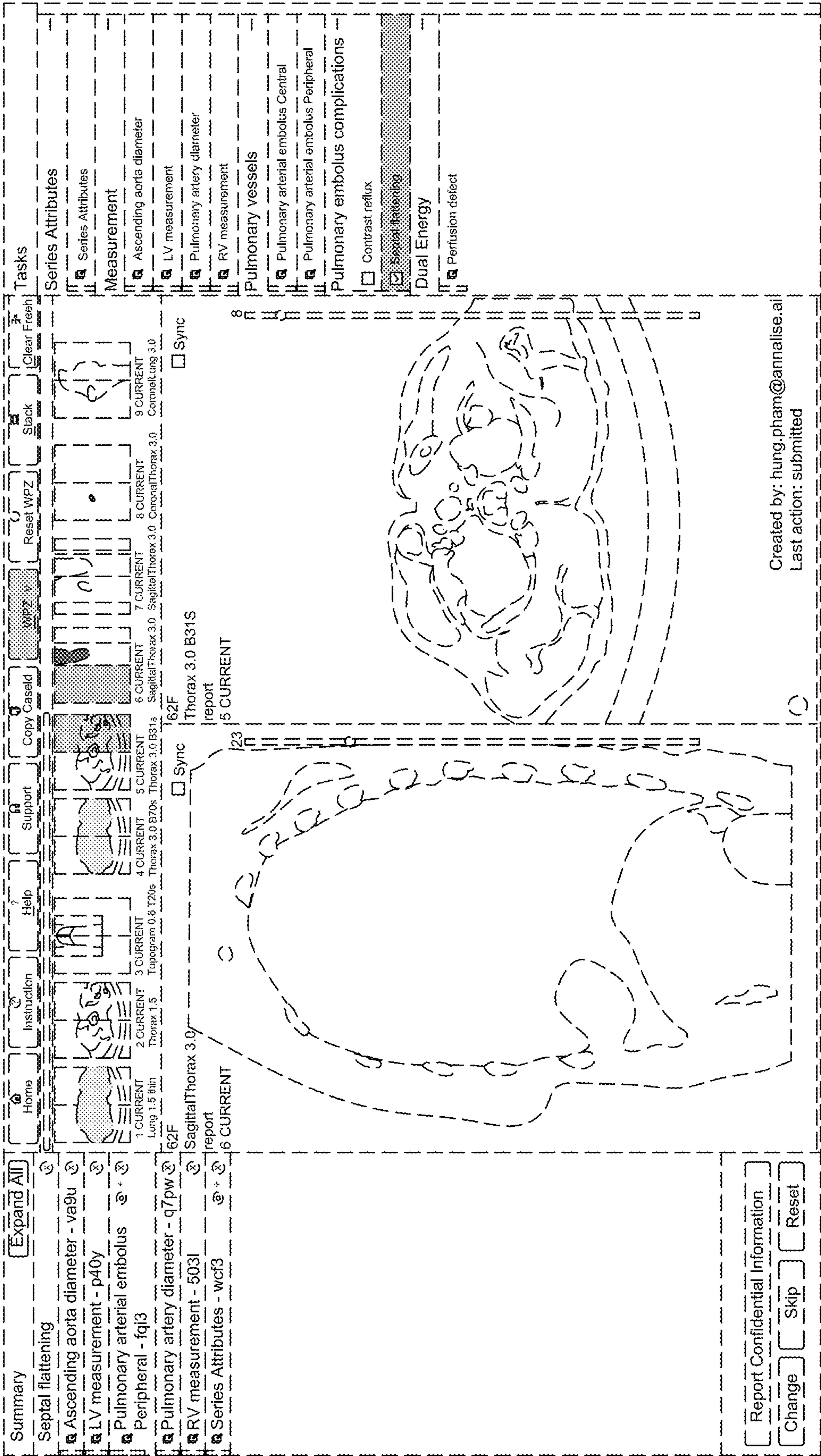

FIG. 1

Summary						Collapse All					
☒ Pulmonary arterial embolus @ - ③											
☒ Peripheral - fqj3											
v Acuity											
☒ Acute											
☐ Chronic											
v Occlusive											
☒ Occlusive											
☐ Non-occlusive											
v Right upper											
☒ Apicoanterior											
☐ Posterior											
v Right middle											
☐ Medial segmental artery											
☐ Lateral segmental artery											
v Right lower											
☐ Superior segmental artery											
☐ Anterior basal segmental artery											
☐ Posterior basal segmental artery											
☐ Medial basal segmental artery											
☐ Lateral basal segmental artery											
v Left upper											
☐ Apical											
☐ Anterior											
☐ Posterior											
v Left lingular											
☐ Superior segmental artery											
☐ Inferior segmental artery											
v Left lower											
☐ Superior segmental artery											
☐ Anterior basal segmental artery											
☐ Posterior basal segmental artery											
☐ Medial basal segmental artery											
☐ Lateral basal segmental artery											
☒ Pulmonary artery diameter - q7pw Ⓢ											
Report Confidential Information											
Change Skip Reset											

Tasks

- ☒ Series Attributes
- Measurement**
 - ☒ Ascending aorta diameter
 - ☒ LV measurement
 - ☒ Pulmonary artery diameter
 - ☒ RV measurement
- Pulmonary vessels**
 - ☒ Pulmonary arterial embolus Central
 - ☒ Pulmonary arterial embolus Peripheral
- Pulmonary embolus complications**
 - ☐ Contrast reflux
 - ☒ Segment narrowing
- Dual Energy**
 - ☒ Perfusion defect

Clear Fresh Stack WPZ Reset WPZ Copy Caseld Support Help Instruction Home

1 CURRENT
Long 1.5 thin

2 CURRENT
Thorax 1.5

3 CURRENT
Topogram 0.6 T20s

4 CURRENT
Thorax 3.0 B70s

5 CURRENT
Thorax 3.0 B31s

6 CURRENT
SagittalThorax 3.0

7 CURRENT
SagittalThorax 3.0

8 CURRENT
Coronallung 3.0

62F Sync report 6 CURRENT

162F Sync report 5 CURRENT

Created by: hung.pham@annalise.ai

Last action: submitted

FIG. 2

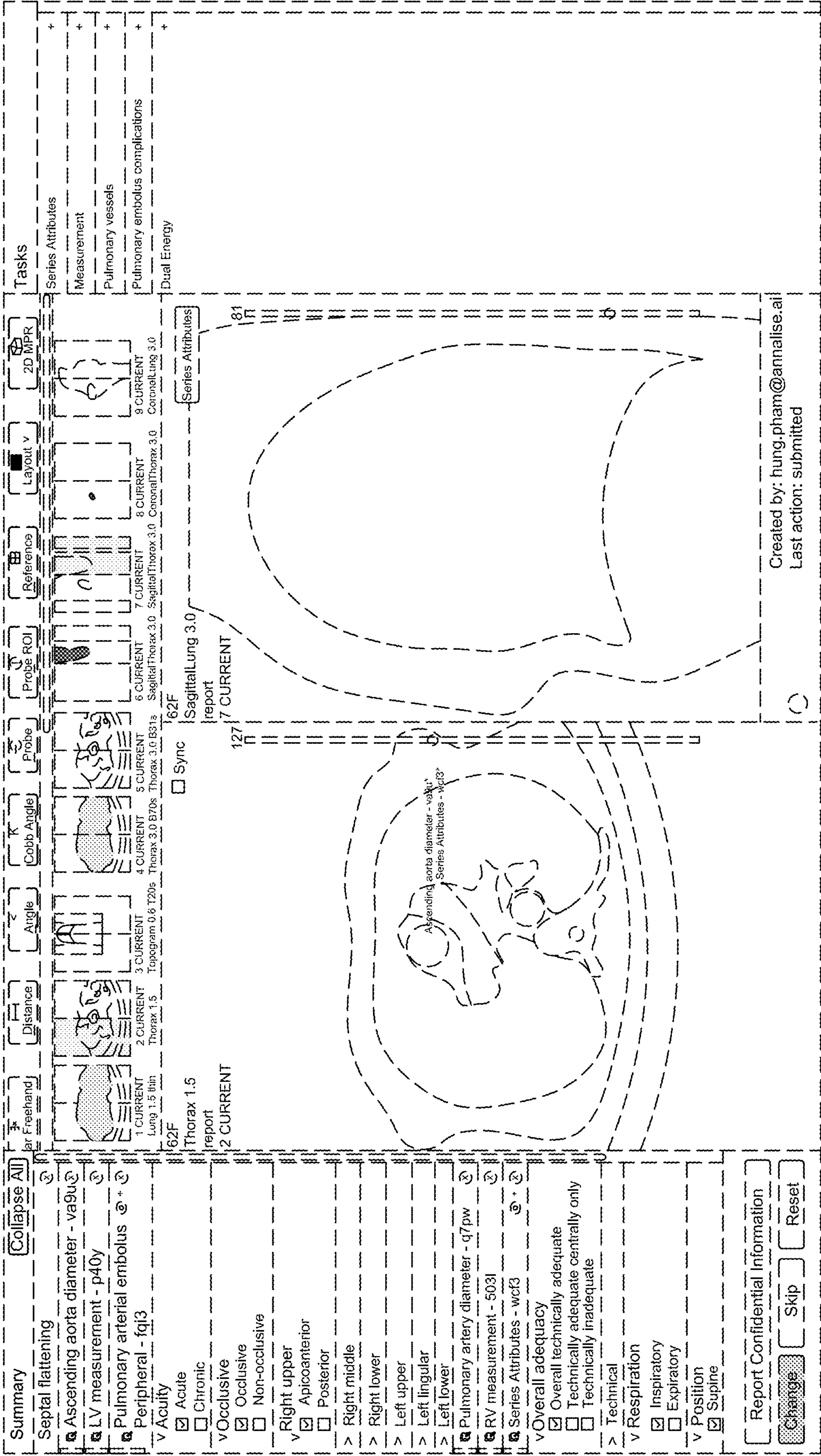

FIG. 3



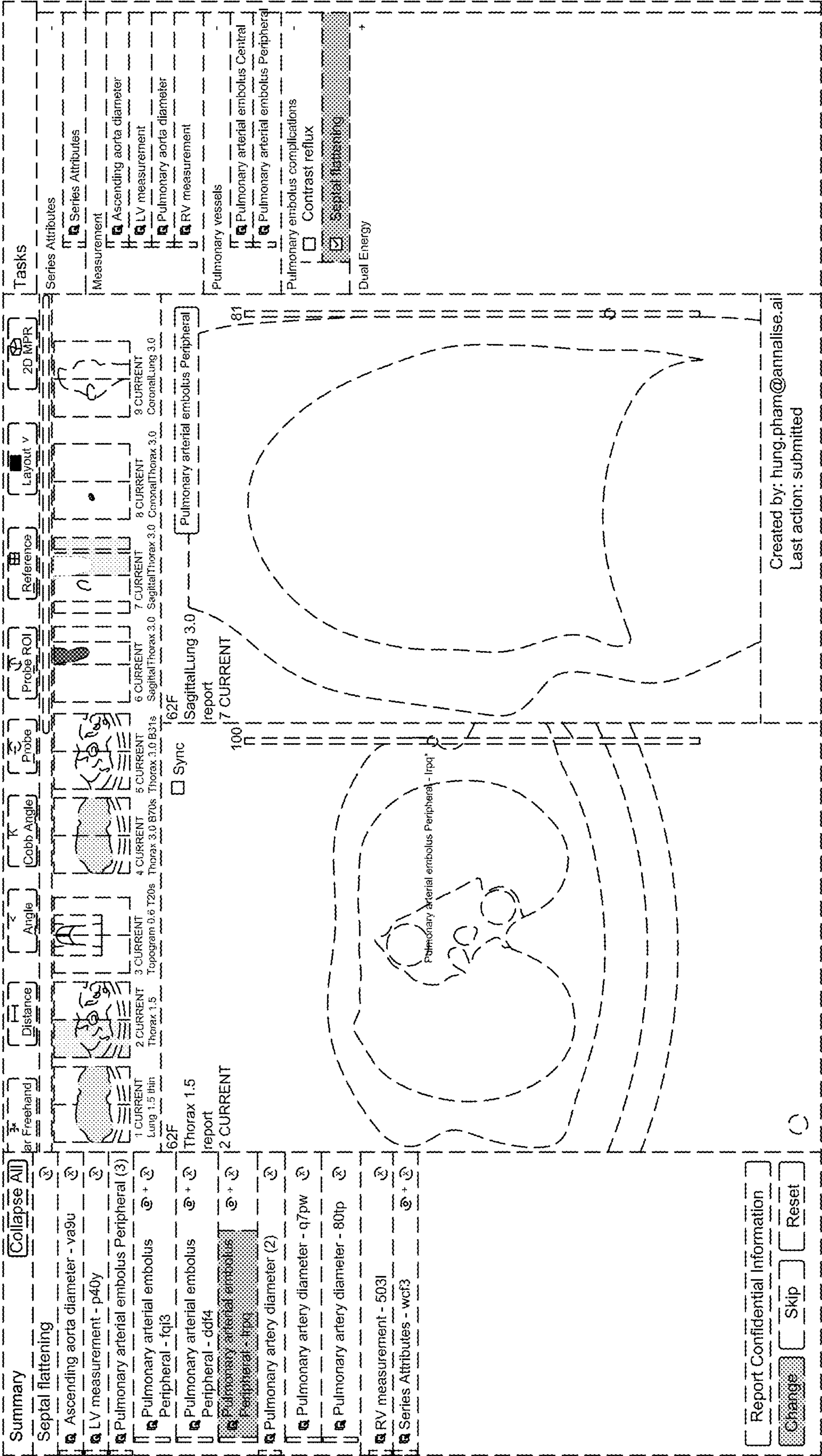

FIG. 5

6. G. L.

6. G. L.

Summary	Collapse All		Home	Instruction	Help	Support	Copy CaseId	WPZ v	Reset WPZ	Stack	Clear Fresh	Tasks
Septal flattening												
☒ Ascending aorta diameter - va9u												
☒ LV measurement - p40y												
☒ Pulmonary arterial embolus Peripheral (2)												
☒ Pulmonary arterial embolus Peripheral - 62F												
☒ v Acuity												
☒ Acute												
☐ Chronic												
☒ v Occlusive												
☒ Occlusive												
☐ Non-occlusive												
☒ v Right upper												
☒ Apicoanterior												
☐ Posterior												
> Right middle												
> Right lower												
> Left upper												
> Left lingular												
> Left lower												
☒ Pulmonary arterial embolus Peripheral - ddf4												
☒ v Acuity												
☐ Acute												
☐ Chronic												
☒ v Occlusive												
☐ Occlusive												
☐ Non-occlusive												
☒ v Right upper												
☐ Apicoanterior												
☐ Posterior												
☒ v Right middle												
☐ Medial segmental artery												
☐ Lateral segmental artery												
Report Confidential Information												
Change Skip Reset												

Series Attributes	Measurement	Series Attributes
☒ Ascending aorta diameter		
☒ LV measurement		
☒ Pulmonary aorta diameter		
☒ RV measurement		
☐ Pulmonary vessels		
☒ Pulmonary arterial embolus Central		
☒ Pulmonary arterial embolus Peripheral		
☐ Pulmonary embolus complications		
☐ Contrast reflux		
☒ Septal flattening		
☐ Dual Energy		
☐ Perfusion defect		

Series Attributes	Measurement	Series Attributes
☒ Ascending aorta diameter		
☒ LV measurement		
☒ Pulmonary aorta diameter		
☒ RV measurement		
☐ Pulmonary vessels		
☒ Pulmonary arterial embolus Central		
☒ Pulmonary arterial embolus Peripheral		
☐ Pulmonary embolus complications		
☐ Contrast reflux		
☒ Septal flattening		
☐ Dual Energy		
☐ Perfusion defect		

Series Attributes	Measurement	Series Attributes
☒ Ascending aorta diameter		
☒ LV measurement		
☒ Pulmonary aorta diameter		
☒ RV measurement		
☐ Pulmonary vessels		
☒ Pulmonary arterial embolus Central		
☒ Pulmonary arterial embolus Peripheral		
☐ Pulmonary embolus complications		
☐ Contrast reflux		
☒ Septal flattening		
☐ Dual Energy		
☐ Perfusion defect		

Series Attributes	Measurement	Series Attributes
☒ Ascending aorta diameter		
☒ LV measurement		
☒ Pulmonary aorta diameter		
☒ RV measurement		
☐ Pulmonary vessels		
☒ Pulmonary arterial embolus Central		
☒ Pulmonary arterial embolus Peripheral		
☐ Pulmonary embolus complications		
☐ Contrast reflux		
☒ Septal flattening		
☐ Dual Energy		
☐ Perfusion defect		

Series Attributes	Measurement	Series Attributes
☒ Ascending aorta diameter		
☒ LV measurement		
☒ Pulmonary aorta diameter		
☒ RV measurement		
☐ Pulmonary vessels		
☒ Pulmonary arterial embolus Central		
☒ Pulmonary arterial embolus Peripheral		
☐ Pulmonary embolus complications		
☐ Contrast reflux		
☒ Septal flattening		
☐ Dual Energy		
☐ Perfusion defect		

Series Attributes	Measurement	Series Attributes
☒ Ascending aorta diameter		
☒ LV measurement		
☒ Pulmonary aorta diameter		
☒ RV measurement		
☐ Pulmonary vessels		
☒ Pulmonary arterial embolus Central		
☒ Pulmonary arterial embolus Peripheral		
☐ Pulmonary embolus complications		
☐ Contrast reflux		
☒ Septal flattening		
☐ Dual Energy		
☐ Perfusion defect		

Series Attributes	Measurement	Series Attributes
☒ Ascending aorta diameter		
☒ LV measurement		
☒ Pulmonary aorta diameter		
☒ RV measurement		

FIG. 7

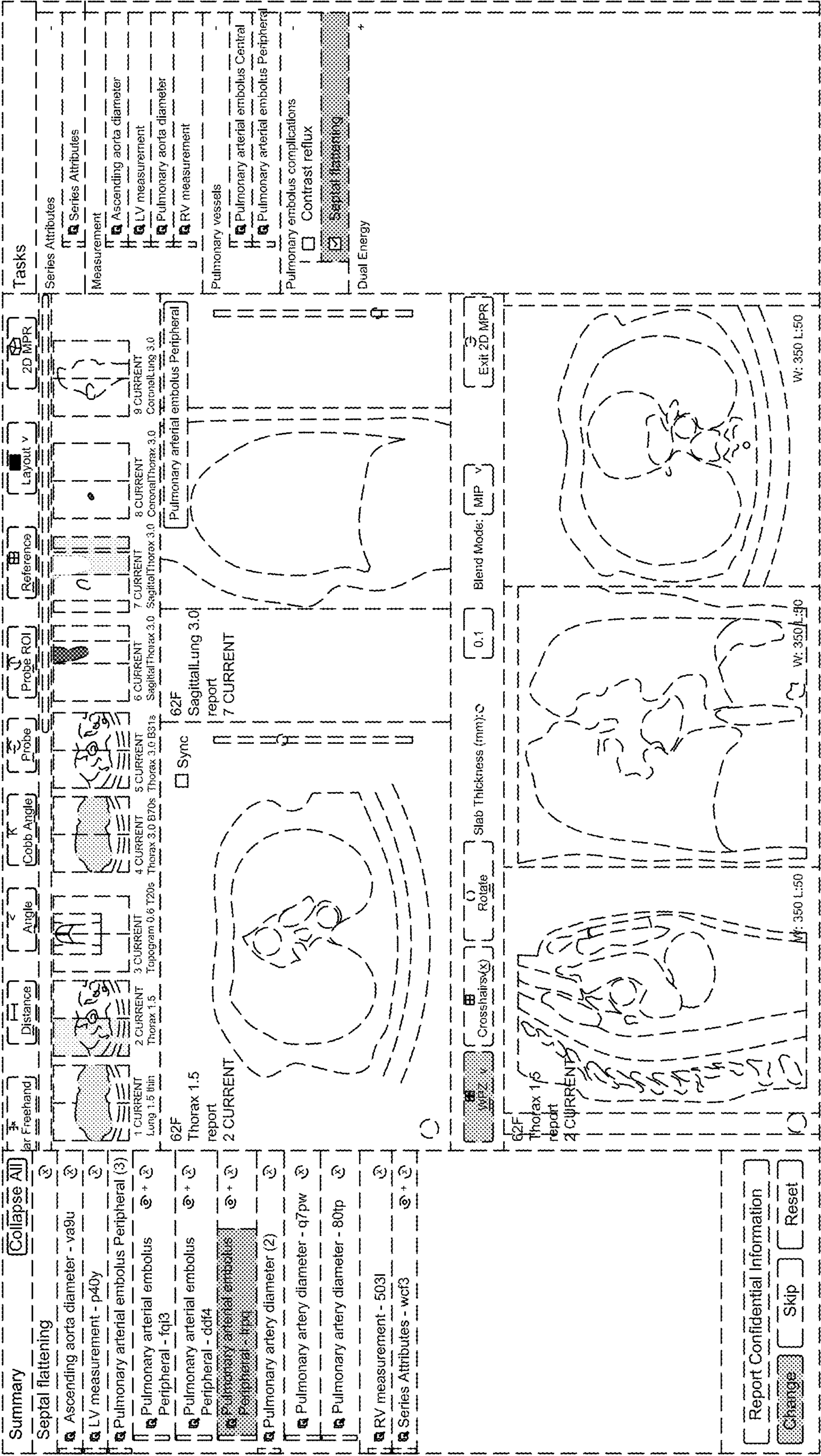

FIG. 8